Three-Quarter View



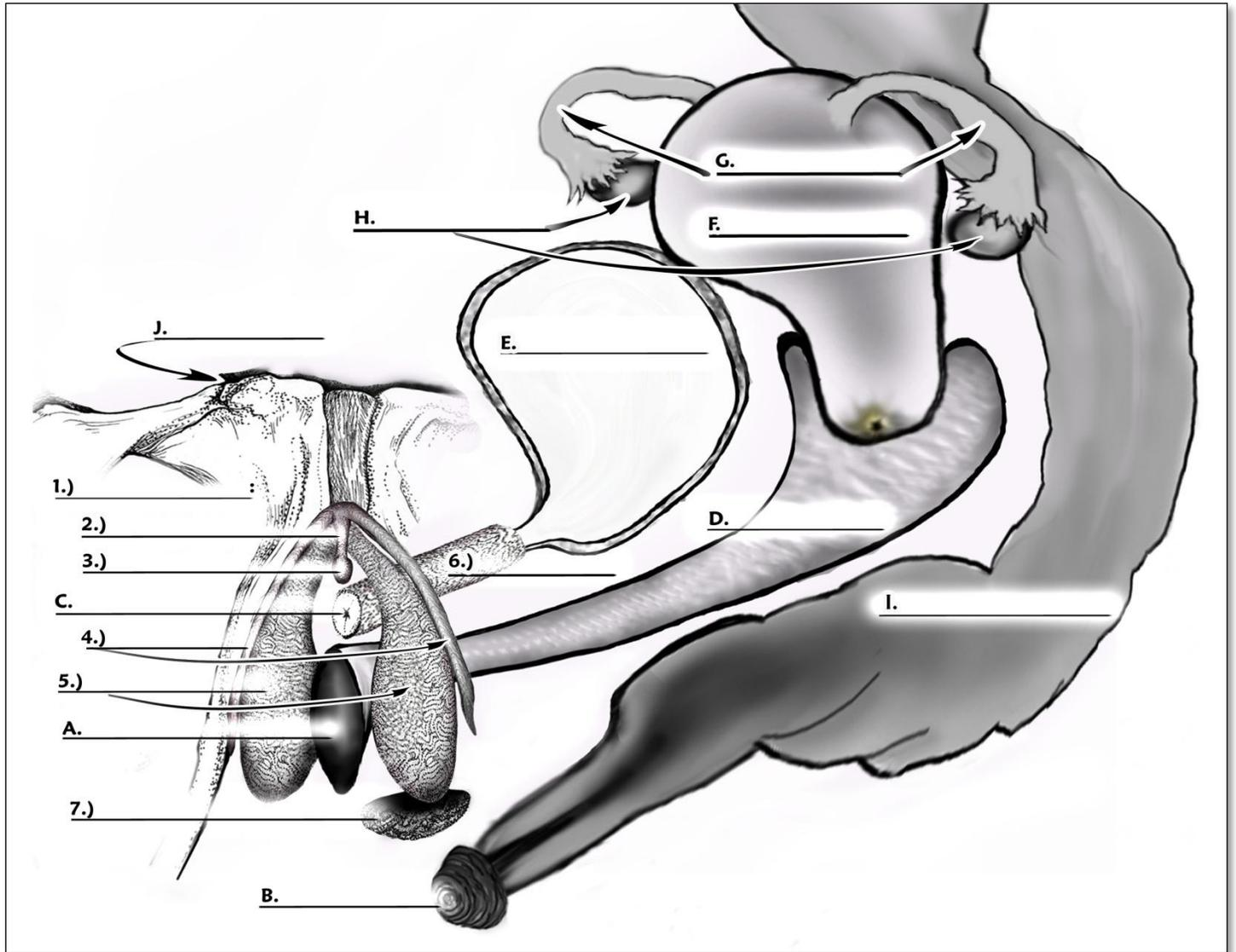

by Sheri Winston (copyright 2009)

From [Women's Anatomy of Arousal – Secret Maps to Buried Pleasure](#)  
by Sheri Winston

EMPOWERING  
ENTERTAINING  
EROTIC EDUCATION  
FOR EVERYONE!

SHERI WINSTON'S  
CENTER FOR THE  
INTIMATE ARTS

[INTIMATEARTSCENTER.COM](http://INTIMATEARTSCENTER.COM)

PO BOX 3184, KINGSTON, NY 12402 | 845-340-1800

Frontal View – Erectile Network & Associated Orifices



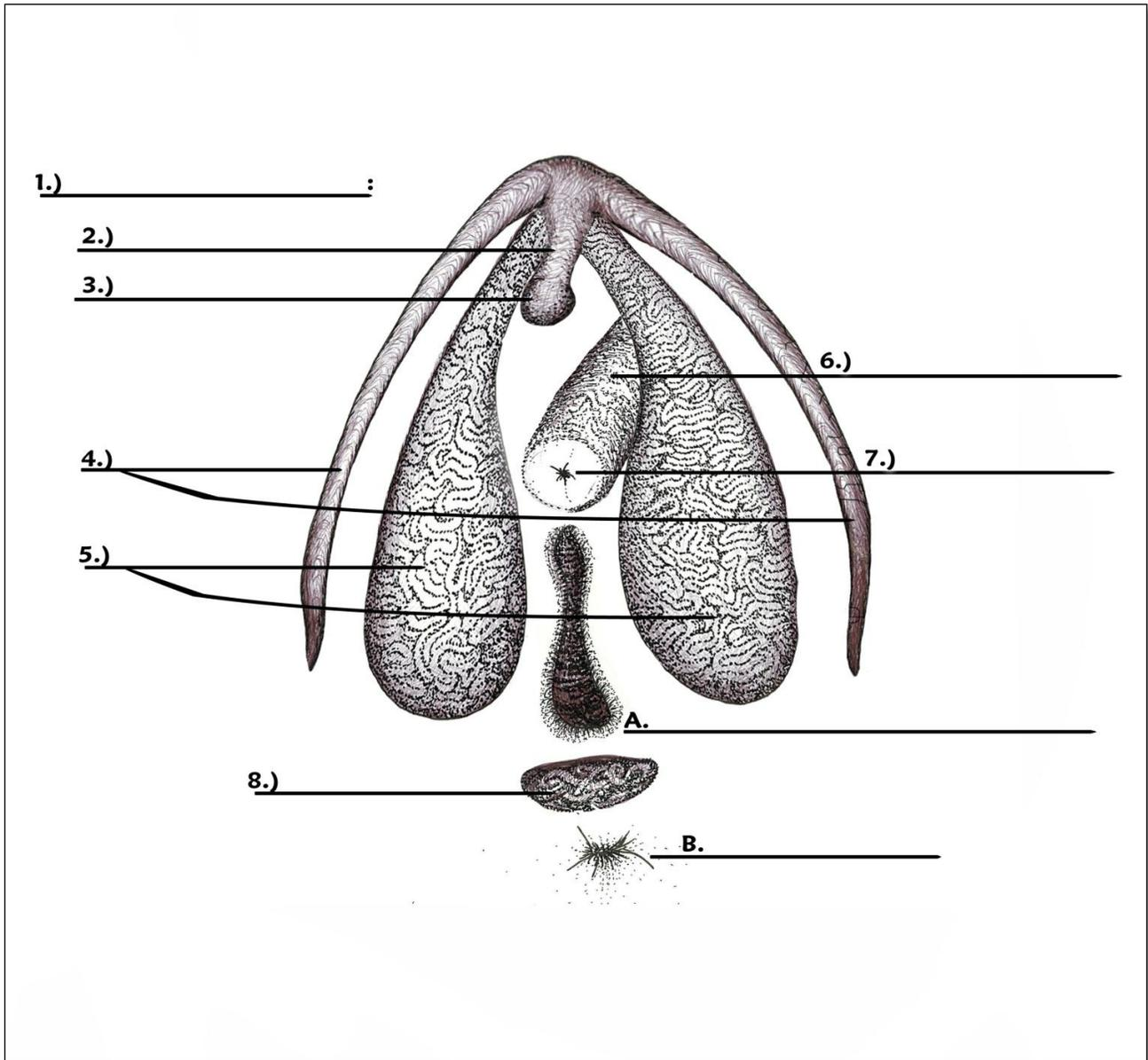

by Sheri Winston (copyright 2009)

From [Women's Anatomy of Arousal – Secret Maps to Buried Pleasure](http://www.intimateartscenter.com)

[INTIMATEARTSCENTER.COM](http://www.intimateartscenter.com)

F. Uterus  
G. Oviducts  
H. Ovaries  
I. Anal Canal  
J. Pubic Bones of the Pelvis

A. Vaginal Orifice  
B. Anus  
C. Meatus (Urethral Orifice)  
D. Vagina  
E. Bladder

1. The Whole Clitoris:  
2. Clitoral Shaft (Body)  
3. Clitoral Head (Glans)  
4. Clitoral Legs (Cura)  
5. Vestibular Bulbs  
6. Urethral Sponge (G-Spot)  
7. Perineal Sponge (Perineal Body)

ANATOMY KEY